

DIP Arthrodesis Using a 2.0mm Cannulated Headless Screw

Indication: Painful DIP joint, Osteoarthritis

Product(s) Used: OsteoMed ExtremiFix 2.0 x 22mm cannulated headless screws

Surgeon: Dr. Hand, Sarasota Memorial Hospital

Patient History

65 year old female with chronic DIP joint pain on right index finger

Treatment

Arthrodesis

Post-Op Results

Successful fusion

Pre-operative



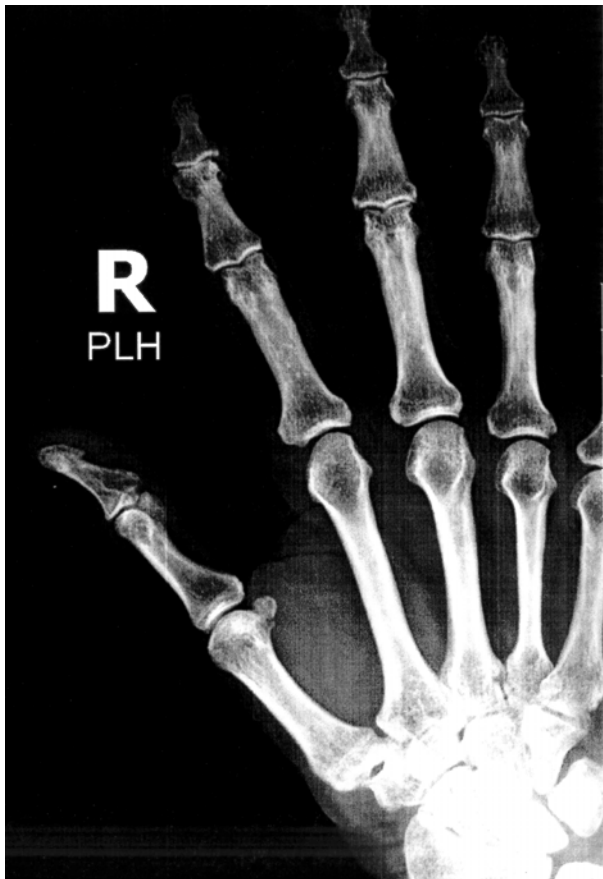

Post-operative

