

# Intra-Articular Phalanx Fracture Treated with 2.0mm Cannulated Lag Screws

**Indication:** Displaced intra-articular proximal phalanx fracture

**Product(s) Used:** OsteoMed ExtremiFix 2.0 x 8mm & 2.0 x 10mm cannulated lag screws

**Surgeon:** Dr. Hand, Sarasota Memorial Hospital

## Patient History

22 year old female; motor vehicle accident

## Treatment

ORIF

## Post-Op Results

Full range of motion

Pre-operative



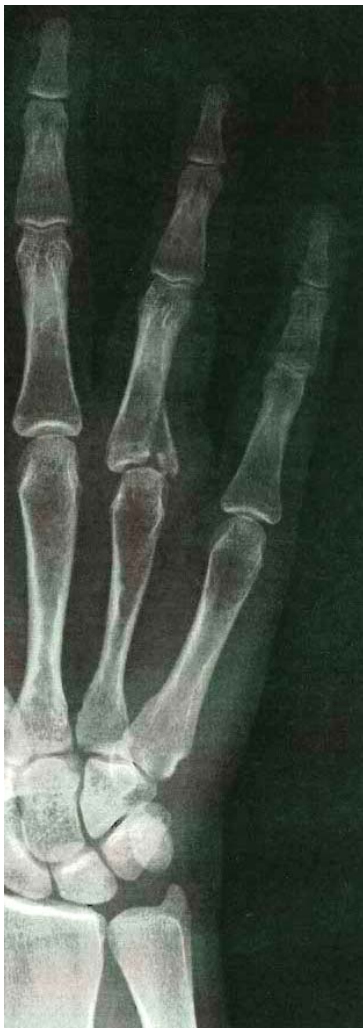

Post-operative

