

Metacarpal Base Fracture Treated with a 2.4mm Cannulated Lag Screw

Indication: Displaced thumb metacarpal base fracture

Product(s) Used: OsteoMed ExtremiFix 2.4 x 10mm cannulated lag screw

Surgeon: Dr. Hand, Sarasota Memorial Hospital

Patient History

14 year old competitive baseball player; Fall on outstretched hand diving for a ball in the outfield

Treatment

ORIF

Post-Op Results

Full range of motion; full function

Pre-operative



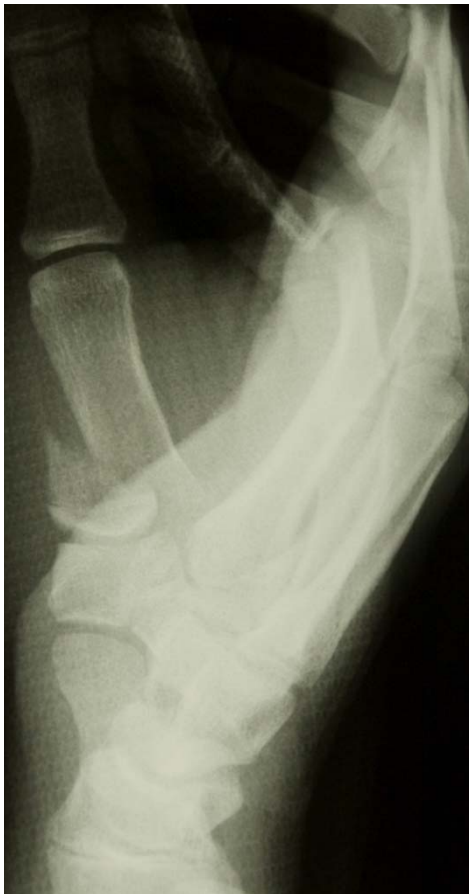

Post-operative

