

Scaphoid Non Union Treated with 3.0mm Cannulated Headless Screw

Indication: Nonunion of right scaphoid

Product(s) Used: OsteoMed ExtremiFix 3.0 x 22mm cannulated headless screws

Surgeon: Dr. Hand, Sarasota Memorial Hospital

Patient History

41 year old male, motor vehicle accident, right wrist pain

Treatment

ORIF

Post-Op Results

Pending further evaluation

Pre-operative



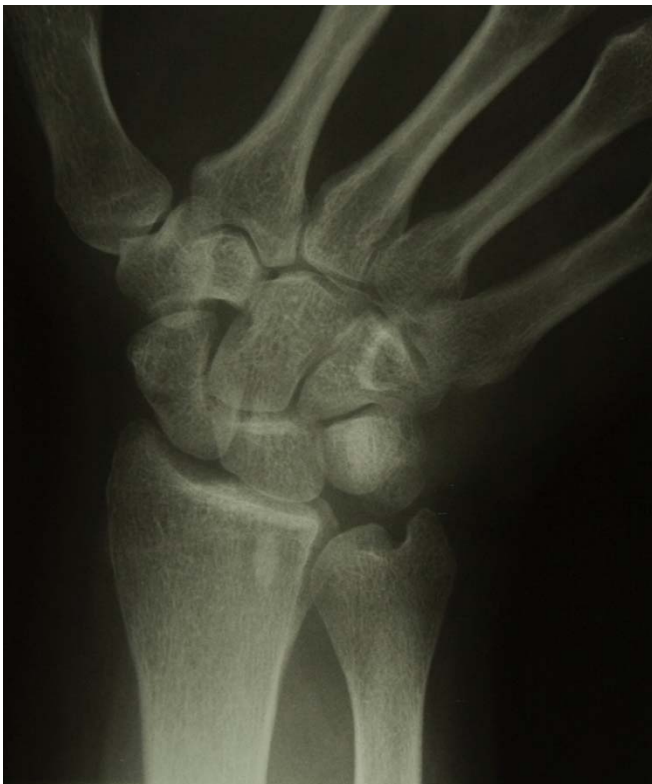

Post-operative

